

Musculus palmaris longus

Beginning: *epicondylus medialis humeri*

Tendon: *retinaculum musculorum flexorum - aponeurosis palmaris*

Innervation: *nervus medianus*

Function:

- stretches the palmar aponeurosis;
- Auxiliary flexion of the elbow joint and wrist.

References

- ČIHÁK, Radomír. *Anatomie 1*. 2. vydání. Praha : Grada, 2001. 497 s. ISBN 80-7169-970-5.



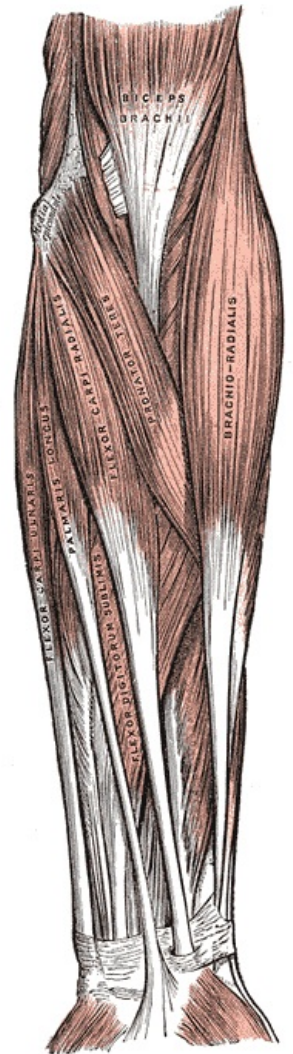

Superficial muscles of front of forearm.