

Musculus extensor pollicis longus

Beginning: the back of the *ulna*.

Tendon: distal article of the thumb.

Innervation: *nervus radialis (ramus profundus)*.

Function: extension of the thumb.

References

- ČIHÁK, Radomír. *Anatomie 1*. 2. vydání. Praha : Grada, 2001. 497 s. ISBN 80-7169-970-5.



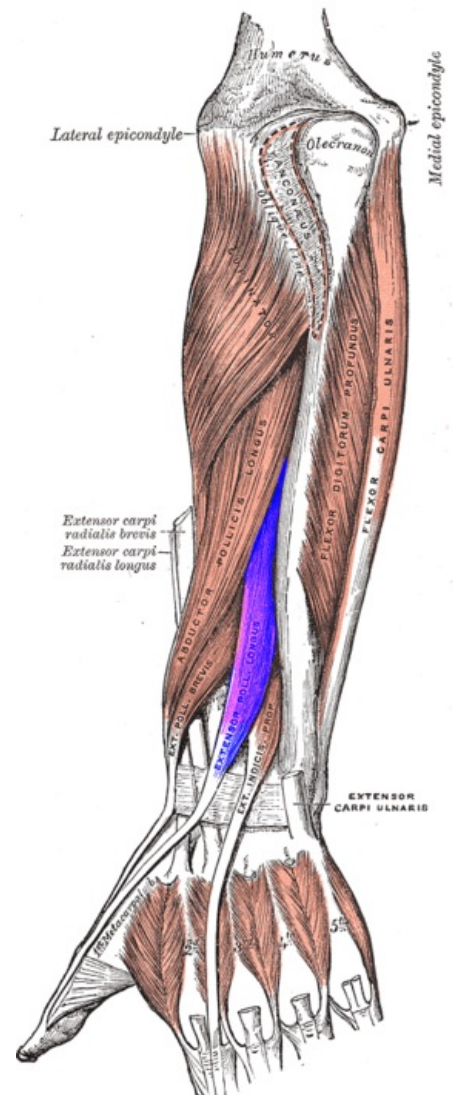

Posterior surface of the forearm. Deep muscles. Extensor pollicis longus muscle is labeled in purple.