

# Musculus extensor hallucis longus

**Origin:** medial surface of the fibula, membrana interossea cruris.

**Attachment:** distal joint of the thumb.

**Innervation:** n. fibularis profundus ( $L_4-S_1$ ).

**Function:** thumb extension, foot dorsiflexion.

## Links

## References

- ČIHÁK, Radomír – GRIM, Miloš. *Anatomie*. 2., uprav. a dopl edition. Grada Publishing, 2002. 470 pp. vol. 1. ISBN 80-7169-970-5.
- VIGUÉ, Jordi. *Atlas lidského těla*. 3. edition. Rebo, 2007. ISBN 978-80-7234-881-7.



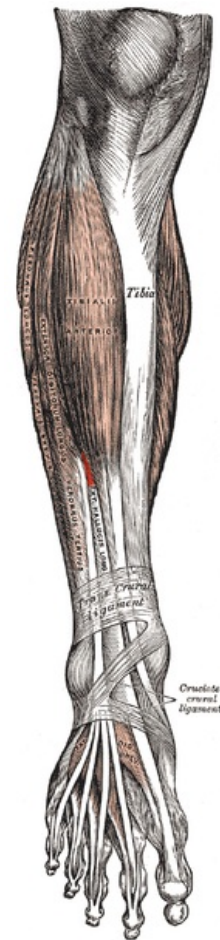

Extensor hallucis longus muscle