

# Musculus coracobrachialis

**Beginning:** *processus coracoideus scapulae*.

**Tendon:** in continuation of *crista tuberculi minoris humeri*.

**Innervation:** *n. musculocutaneus* (C6 and C7).

**Function:** auxiliary adduction and auxiliary ventral flexion of the shoulder joint.

**Blood supply:** *a. circumflexa humeri cranialis*

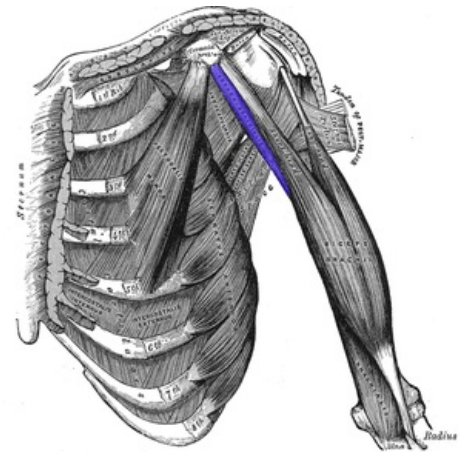

Image of the Coracobrachialis muscle.

## References

- ČIHÁK, Radomír a Miloš GRIM. *Anatomie*. 2., uprav. a dopl vydání. Praha : Grada Publishing, 2002. 470 s. sv. 1. ISBN 80-7169-970-5.