

Maxillary artery and its branches

Under construction / Forgotten

This article was marked by its author as *Under construction*, but the last edit is older than 30 days. If you want to edit this page, please try to contact its author first (you will find him in the history (https://www.wikilectures.eu/index.php?title=Maxillary_artery_and_its_branches&action=history)). Watch the page as well. If the author will not continue in work, remove the template {{Under construction}} and the page.

Last update: Tuesday, 17 Mar 2015 at 12.18 am.

Parts of maxillary artery

- Mandibular
- Pterygoid
- Pterygopalatine

BRANCHES OF MAXILLARY ARTERY

Mandibular part

- Deep auricular artery
- Anterior tympanic artery
- Mandibular artery
- Middle meningeal artery
- Accessory meningeal artery



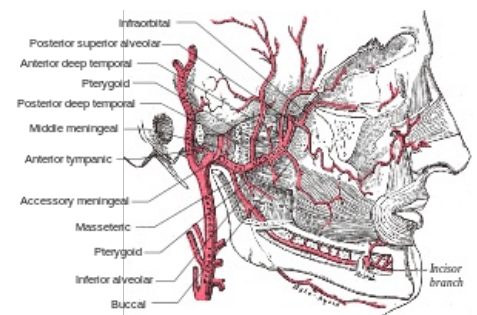

Maxillary artery

Pterygoid part

- Posterior deep temporal artery
- Lateral pterygoid artery
- Anterior deep temporal artery
- Medial pterygoid artery
- Buccinator artery

Pterygopalatine part

- Descending palatine artery
- Posterior superior alveolar artery
- Infraorbital artery
- Sphenopalatine artery