

Digitus malleus

Under construction / Forgotten

This article was marked by its author as *Under construction*, but the last edit is older than 30 days. If you want to edit this page, please try to contact its author first (you will find him in the history (https://www.wikilectures.eu/index.php?title=Digitus_malleus&action=history)). Watch the page as well. If the author will not continue in work, remove the template `{{Under construction}}` and the page.

Last update: Wednesday, 29 Mar 2023 at 11.10 pm.

This article has been translated from WikiSkripta; ready for the **editor's review**.

Digitus malleus means **hammer** a ring.

Etiology

It occurs in association with Hallux valgus and transverse flat feet.

Clinic

Hammer ring

Fingers in basic MTF thumb joint in dorsiflexion. In the 1st intervertebral joint in flexion. Painful bursitis and corns above the 1st interarticular joint. Bruises on the belly of the thumb. It most often affects the 2nd finger.

Club ring

Contracture in the 2nd interarticular joint - in flexion. The 1st intervertebral joint is stretched.

Therapy

Operating. Resection of the head of the phalanx. (Operation Sec. Post).

Links

Related Articles

- Finger deformities
 - Hallux varus
 - Hallux valgus
 - Hallux rigidus

References

- SOSNA, A – VAVŘÍK, P – KRBEČ, M, et al. *Základy ortopedie*. 1. edition. Triton, 2001. pp. 175. ISBN 80-7254-202-8.

KLADÍVKOVÝ PRST



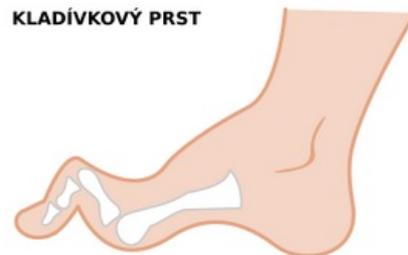

Hammer ring

PALÍČKOVÝ PRST



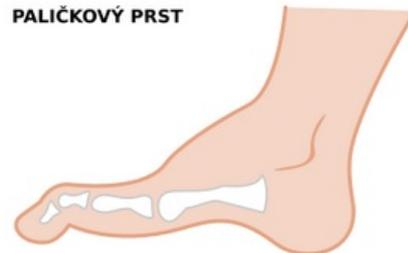

Gavel ring

DRÁPOVITÝ PRST



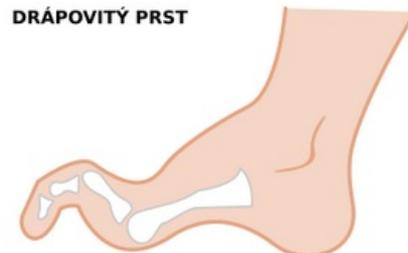

Clawed ring