Adrenal gland (image)



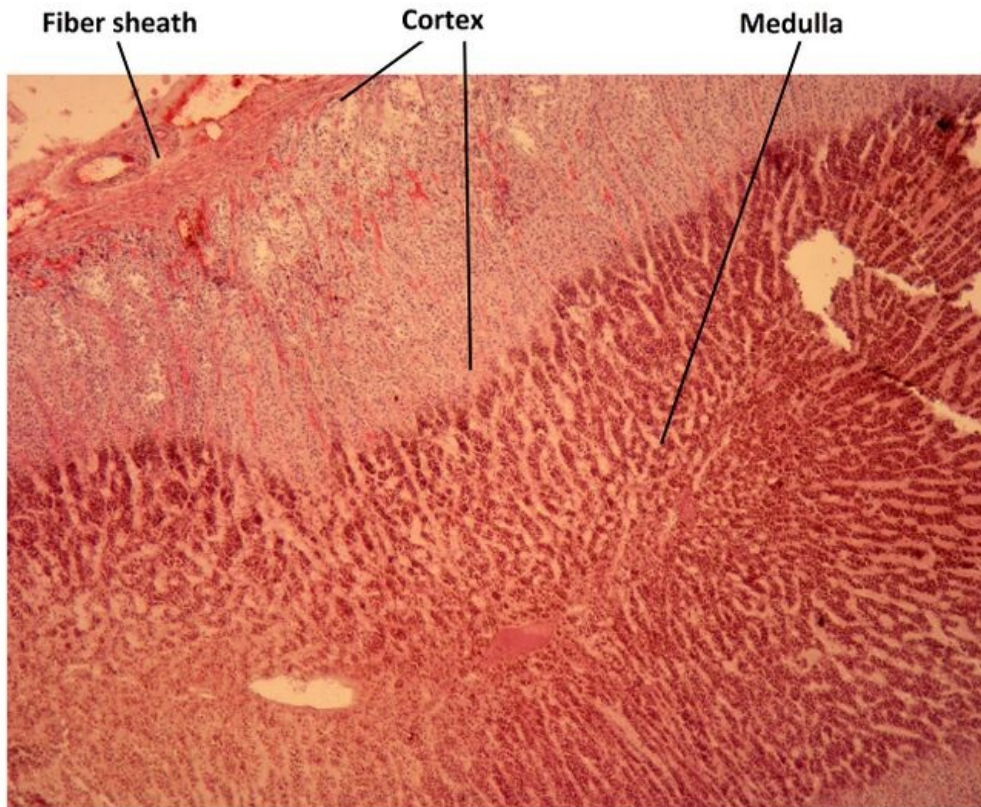

Adrenal gland (glandula suprarenalis) - H&E stain

Cortex and medulla of the adrenal gland