Adrenal gland, detail (image)



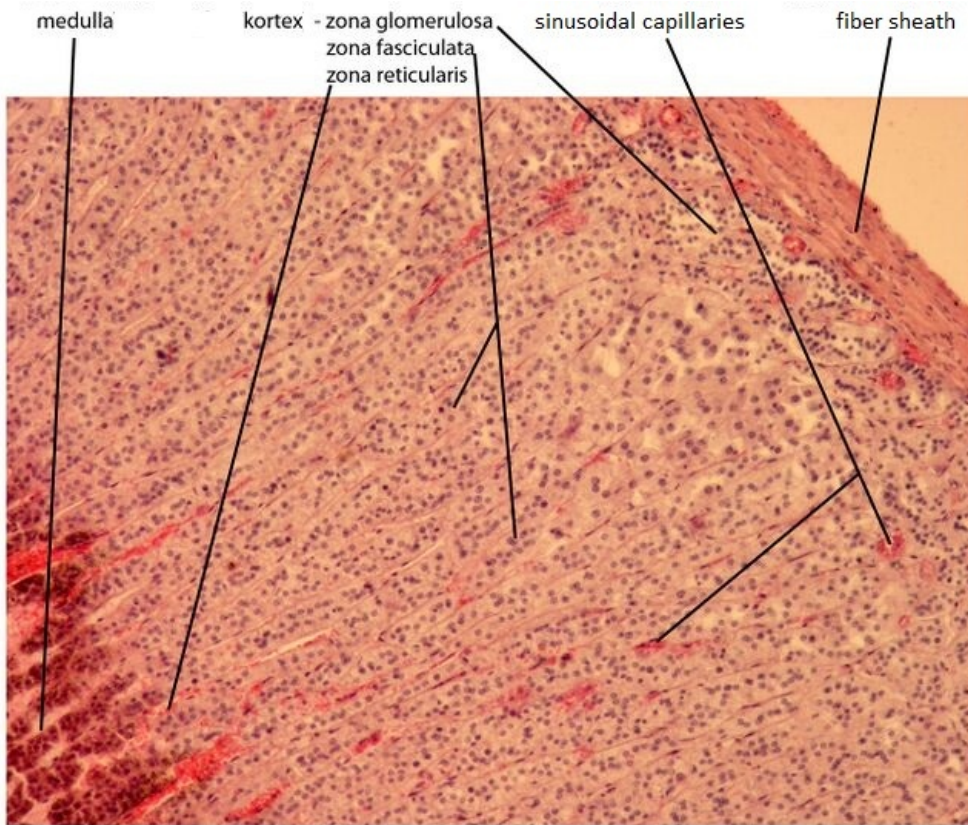

Adrenal gland (glandula suprarenalis) - H&E stain

Detailed image of the adrenal gland